

AG/LF

AG/LF

KIRGHIZ
ECURIE LES AUBLEUX/ ECURIES JBP

4/7/2025
PIED face Gauche

AG/LF



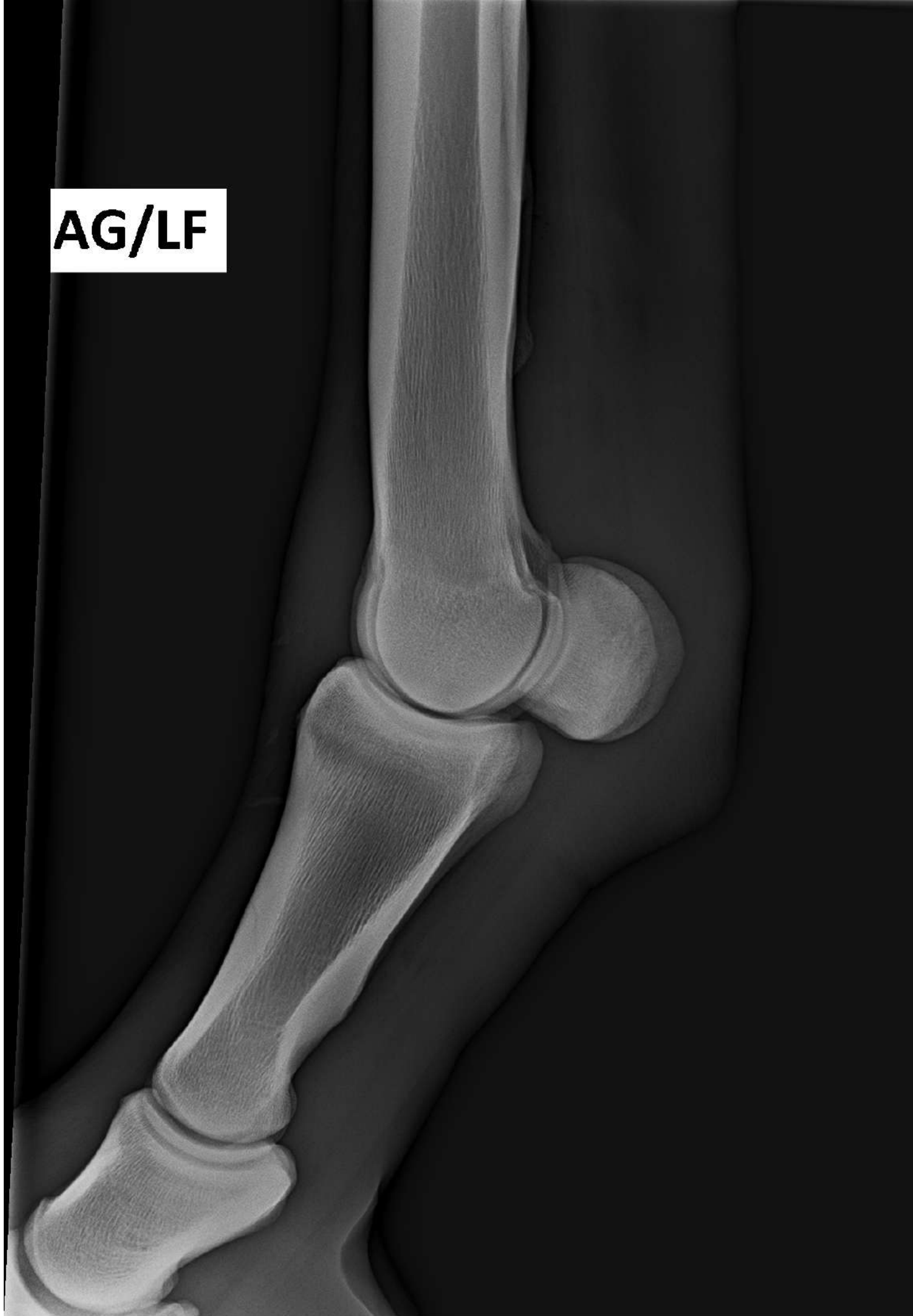

AG/LF

PG/LH

PG/LH

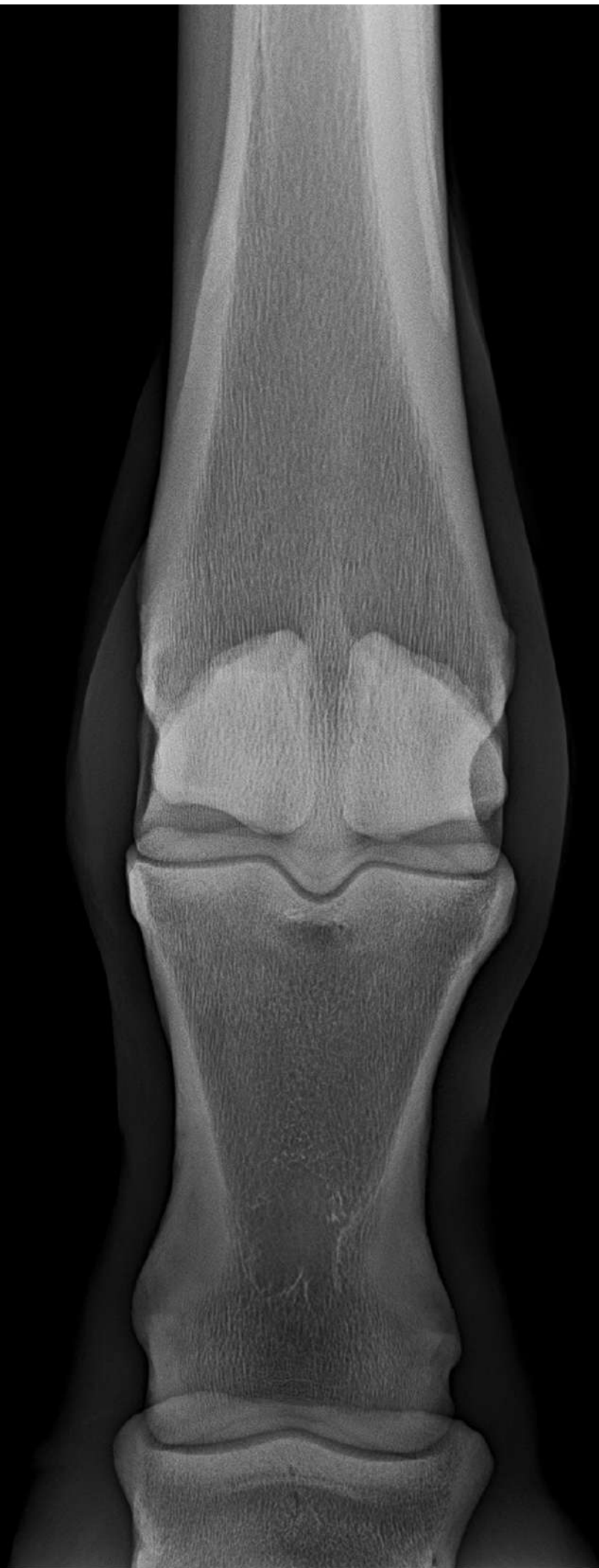

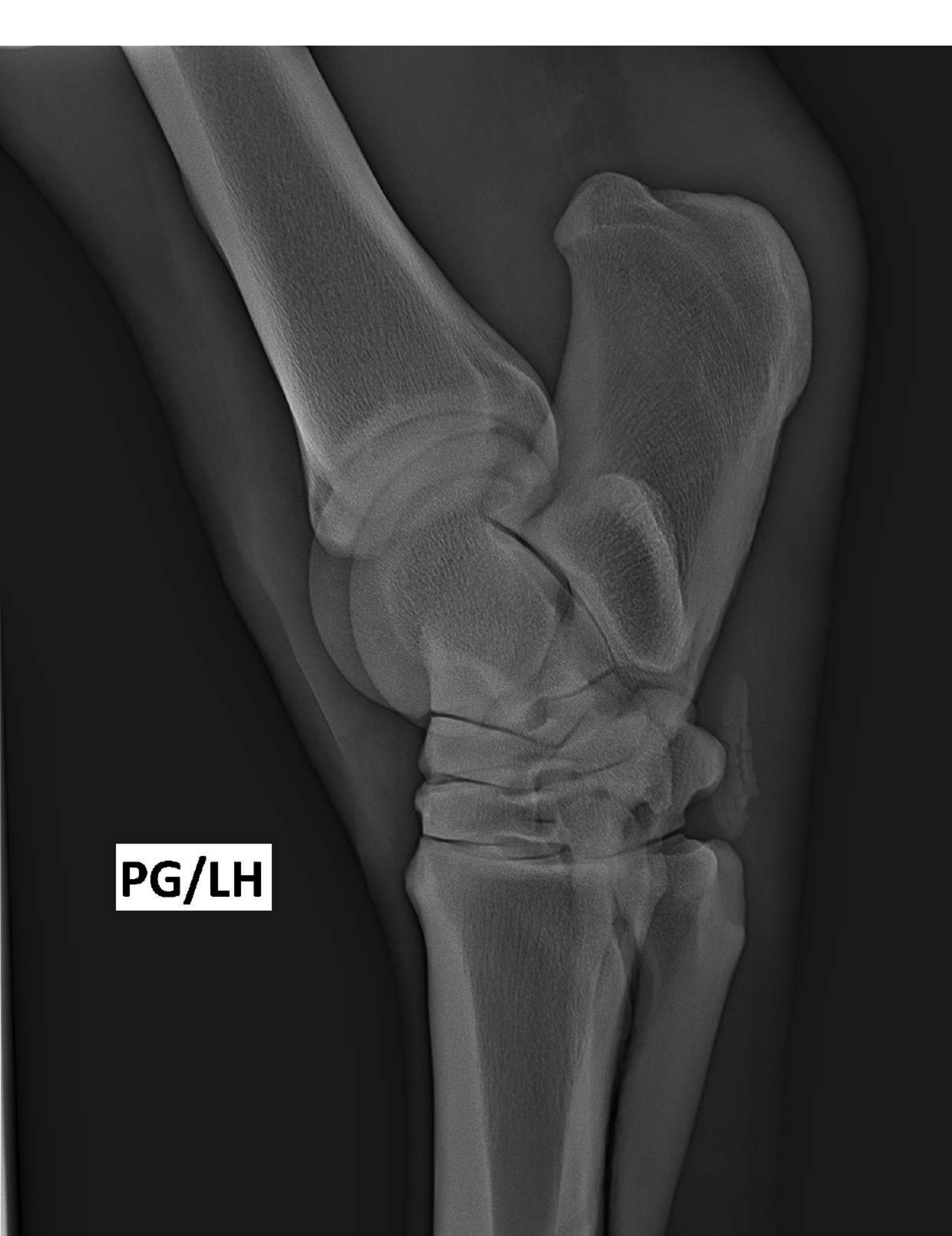

PG/LH



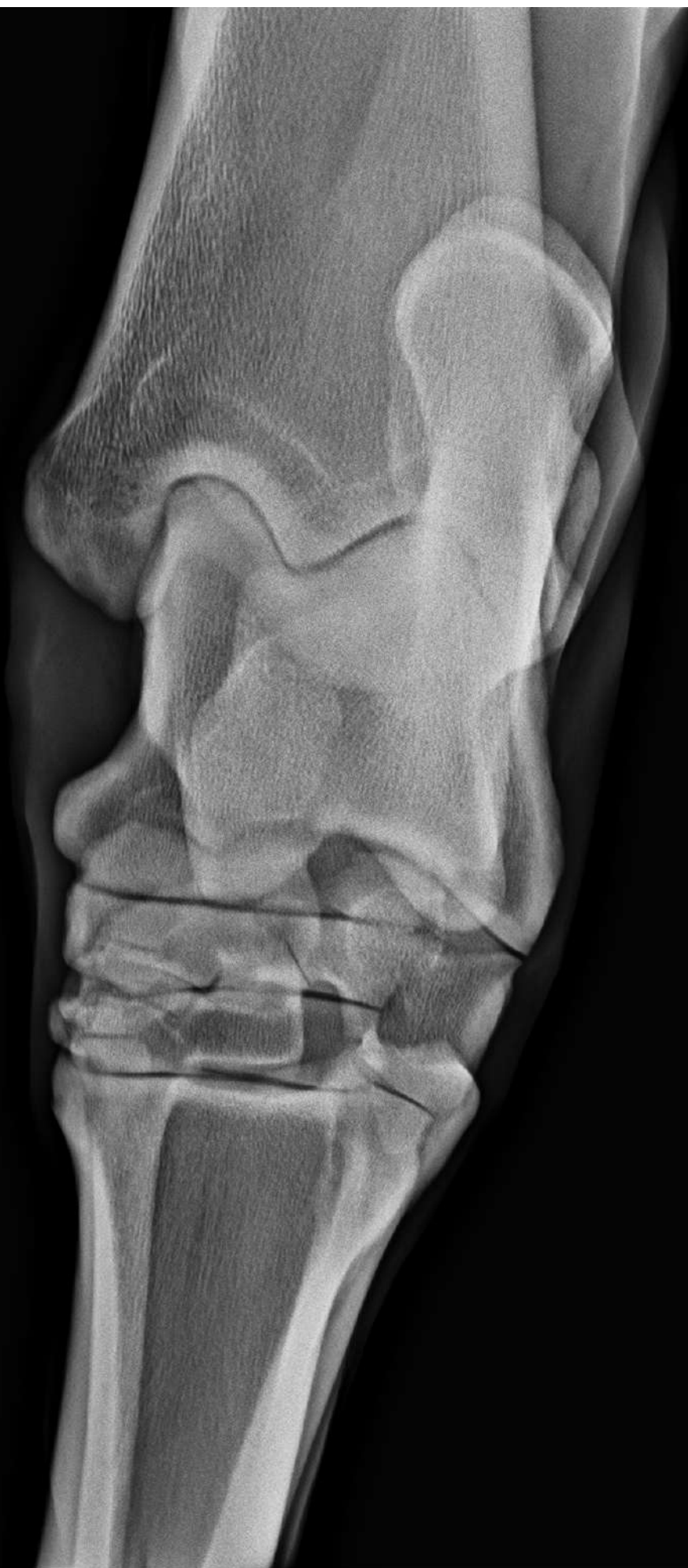

PG/LH



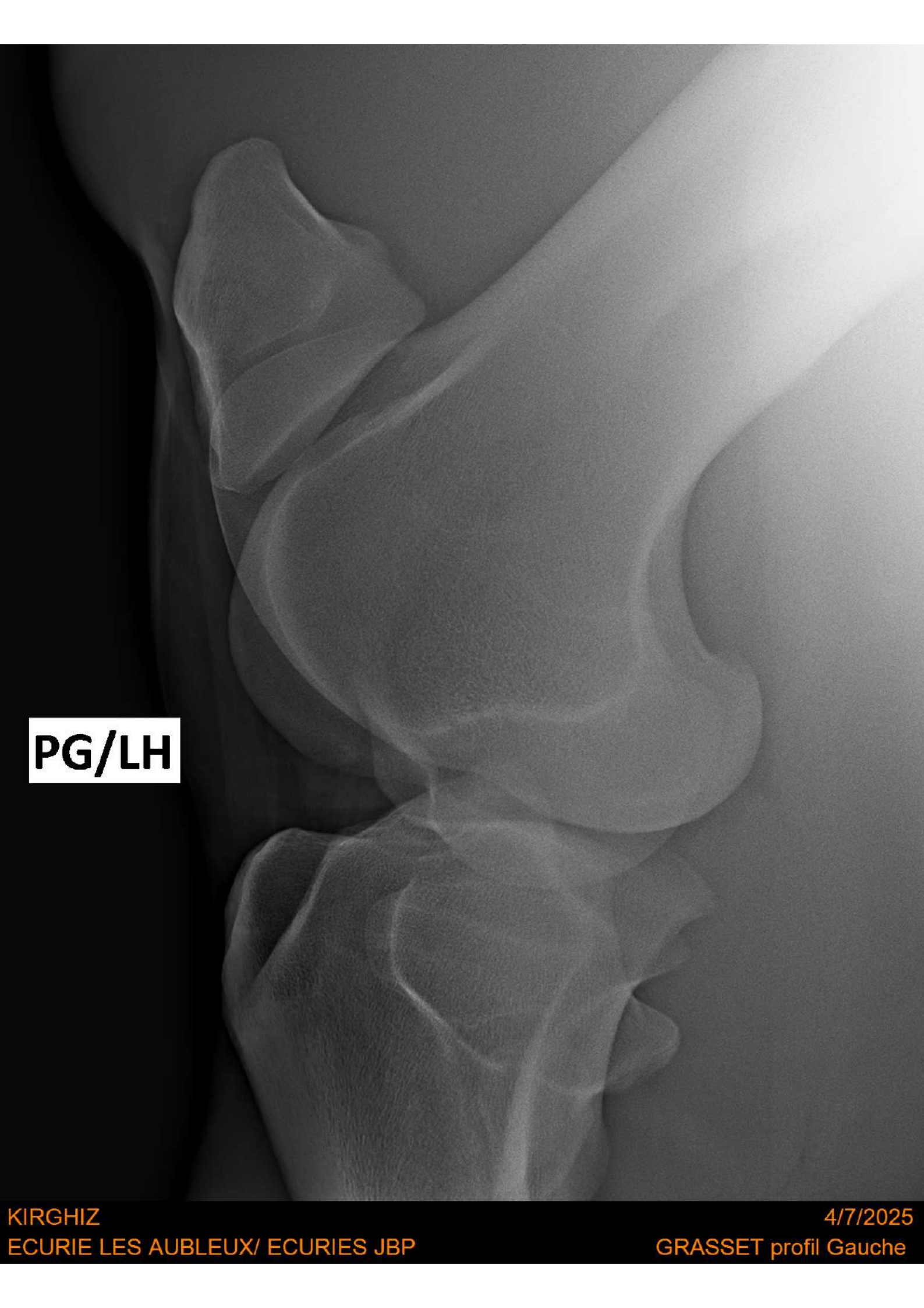

PG/LH



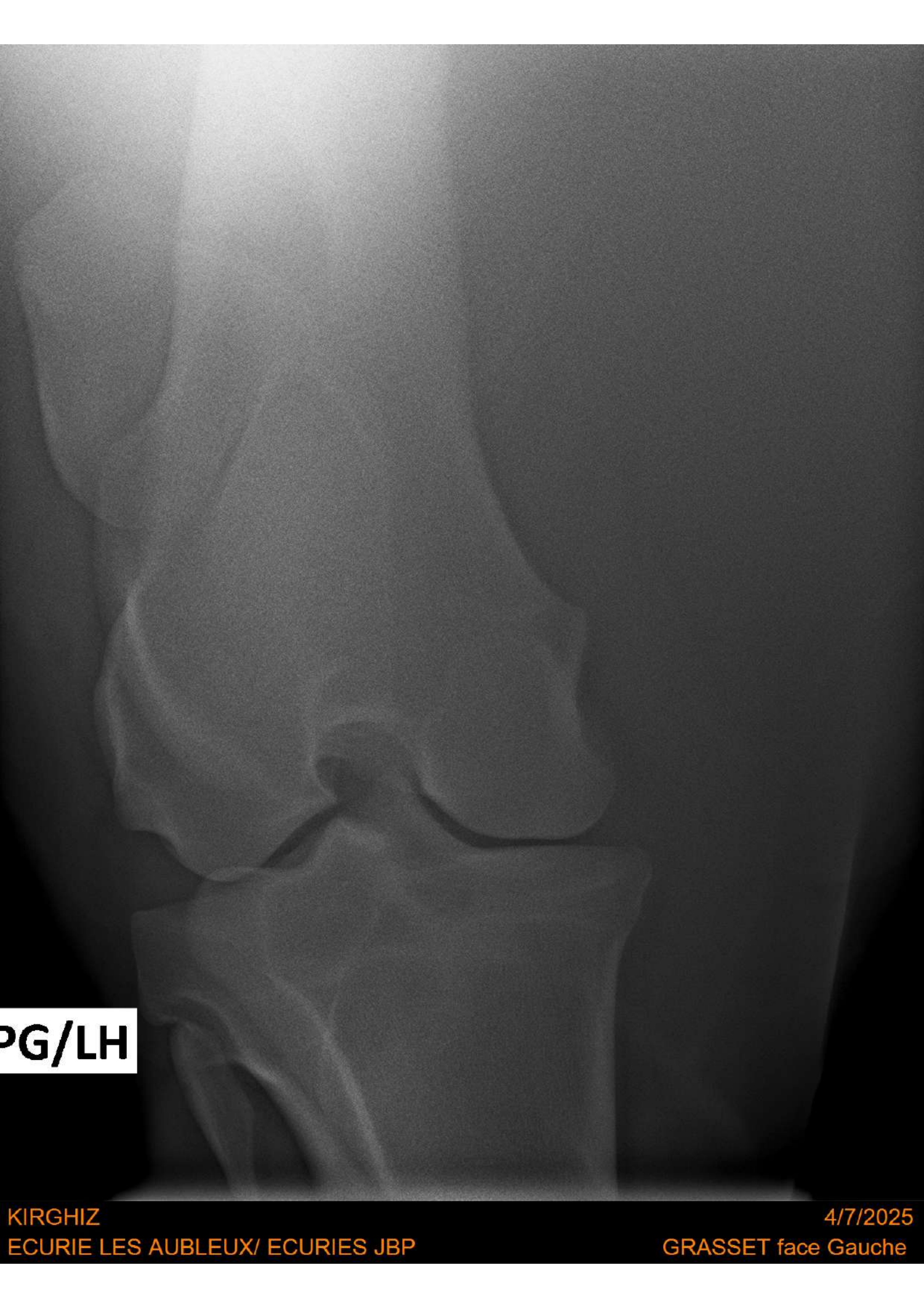

PG/LH

KIRGHIZ
ECURIE LES AUBLEUX/ ECURIES JBP

4/7/2025
GRASSET face Gauche

AD/RF

KIRGHIZ
ECURIE LES AUBLEUX/ ECURIES JBP

4/7/2025
PIED profil Droit

AD/RF



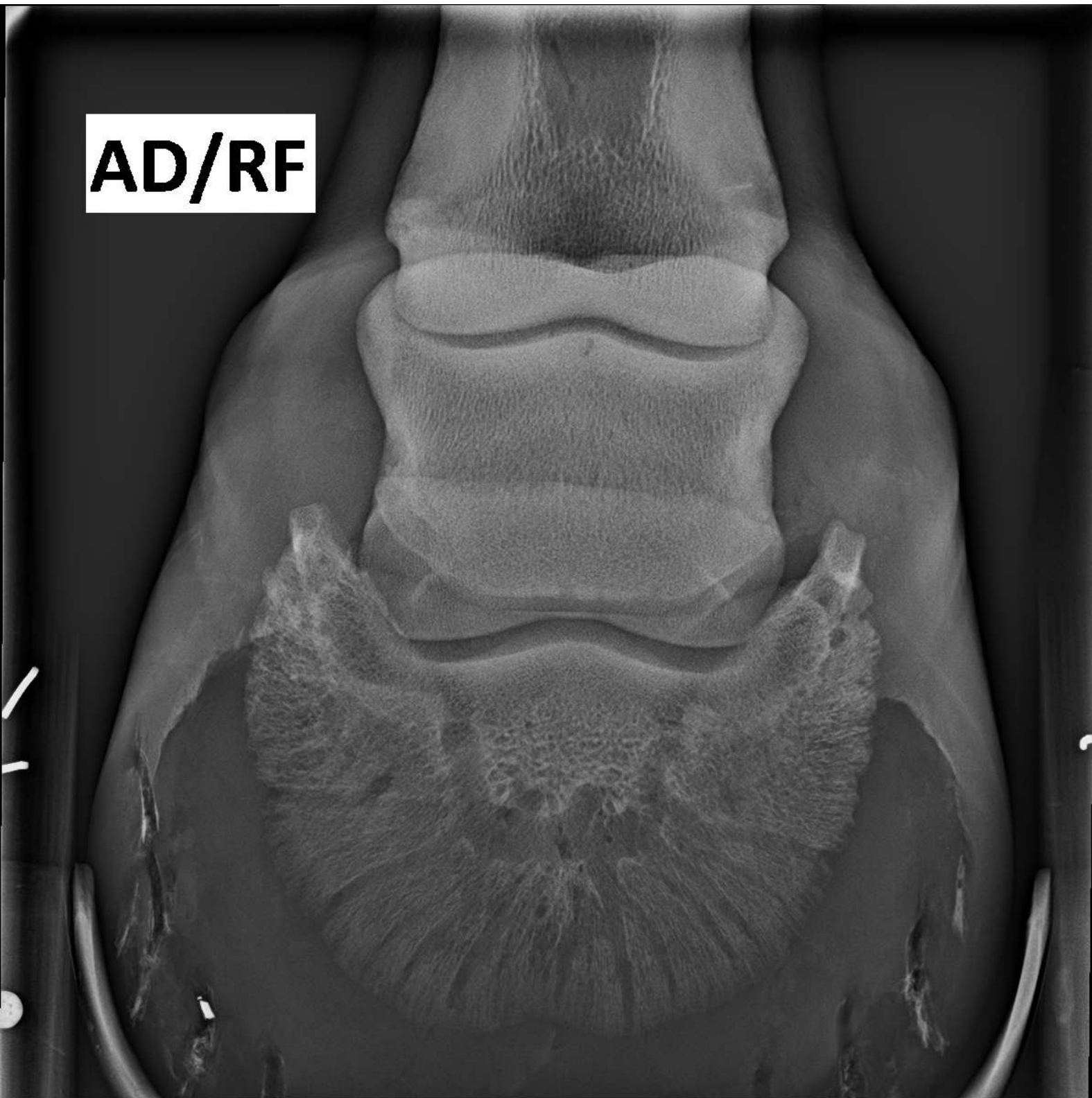

KIRGHIZ
ECURIE LES AUBLEUX/ ECURIES JBP

4/7/2025
PIED face Droit



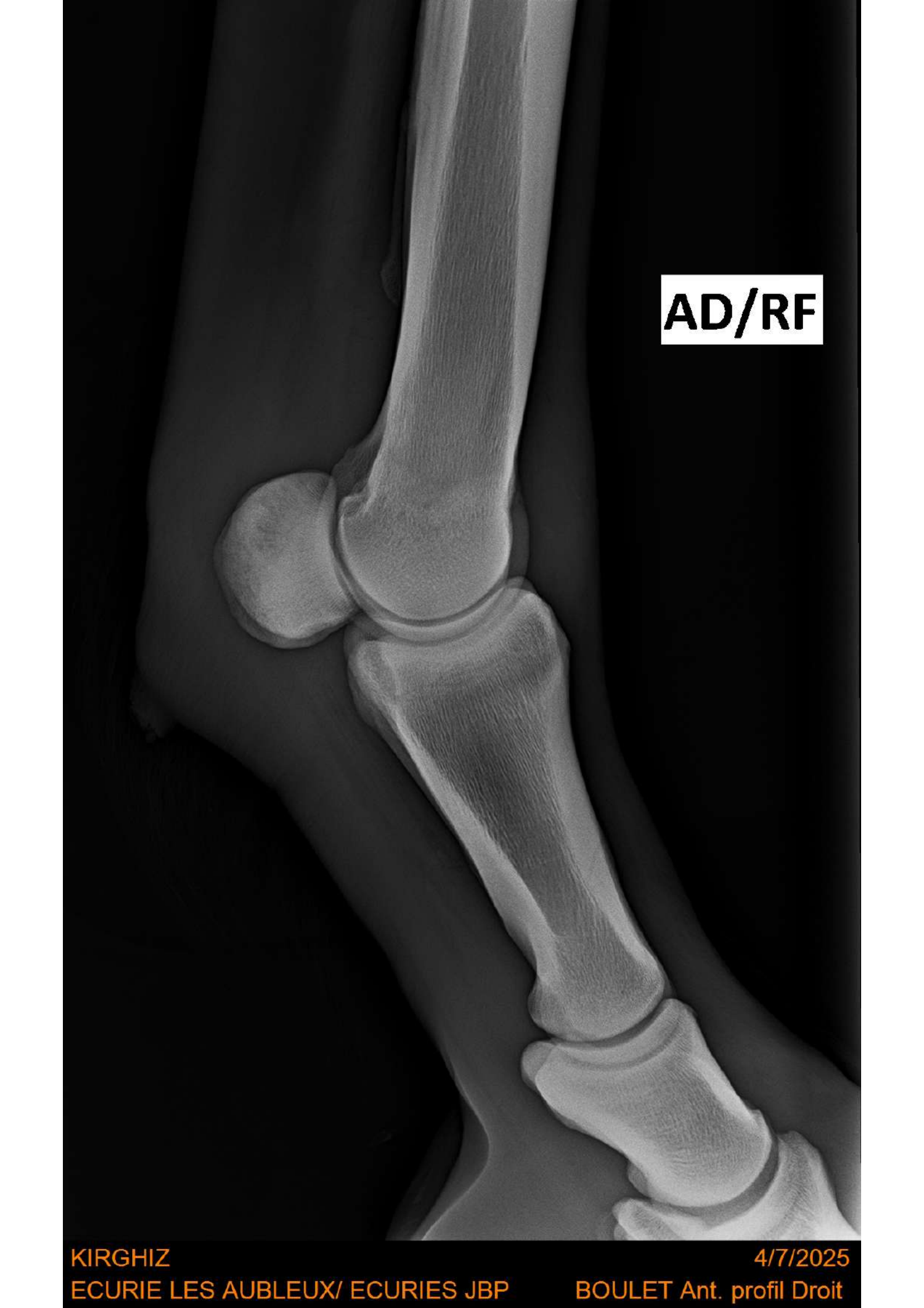

AD/RF

AD/RF

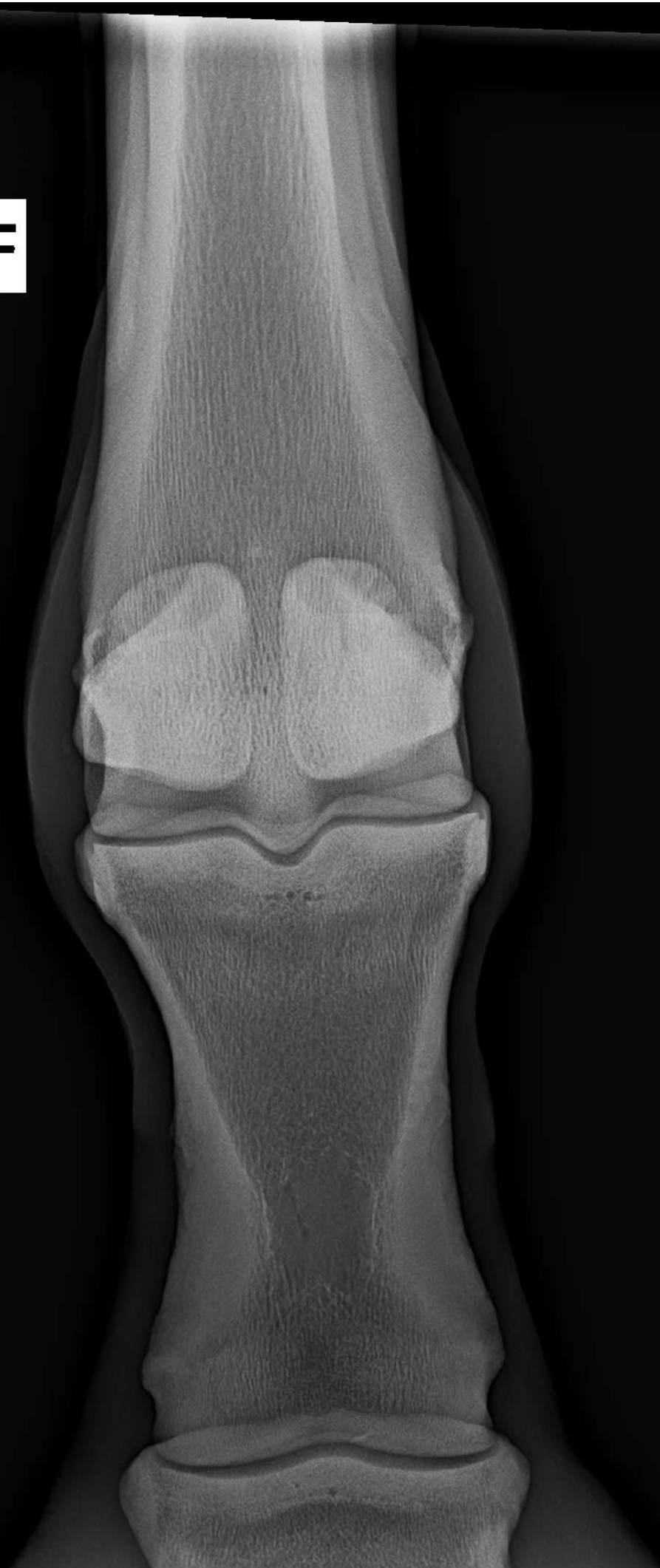

PD/RH



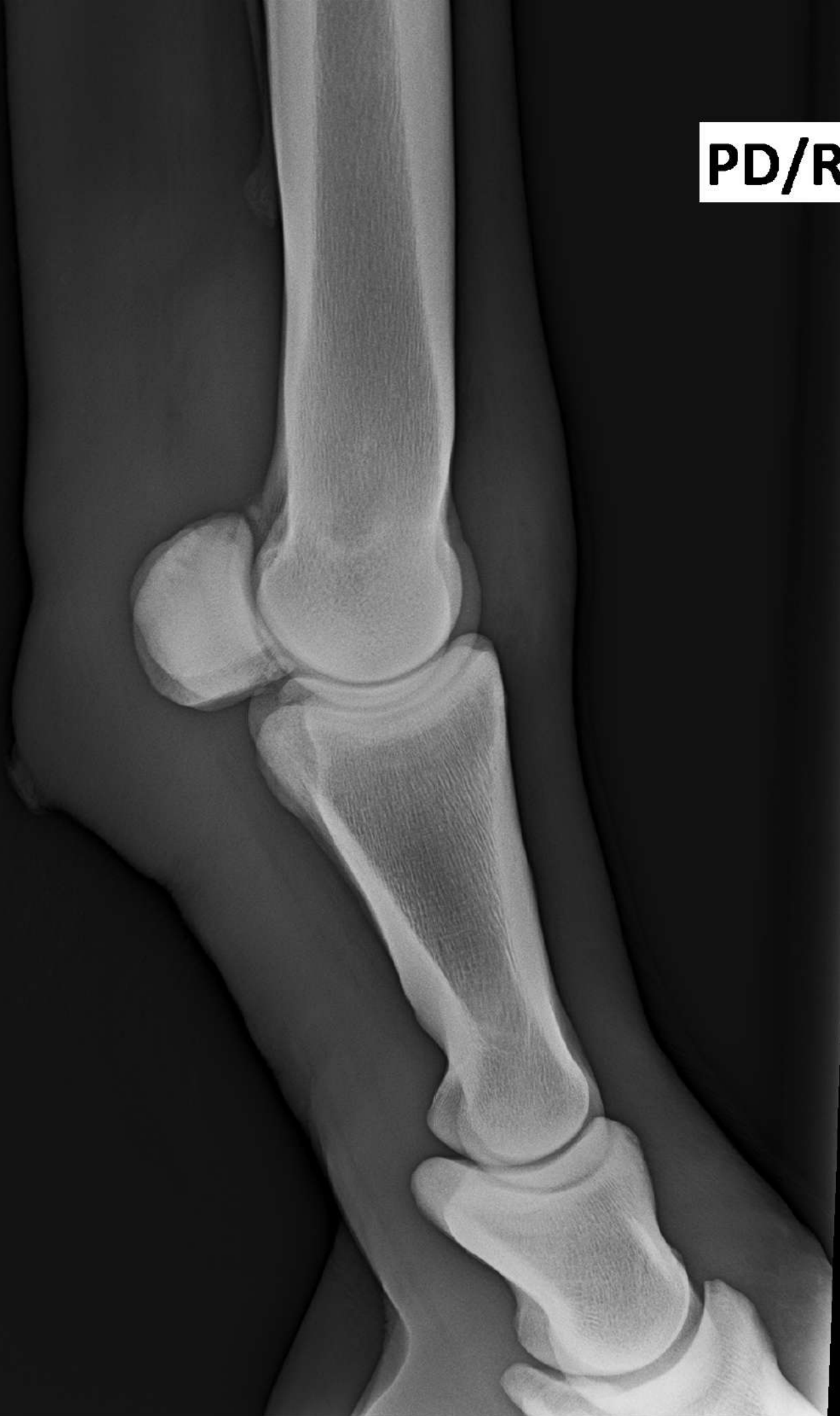

PD/RH



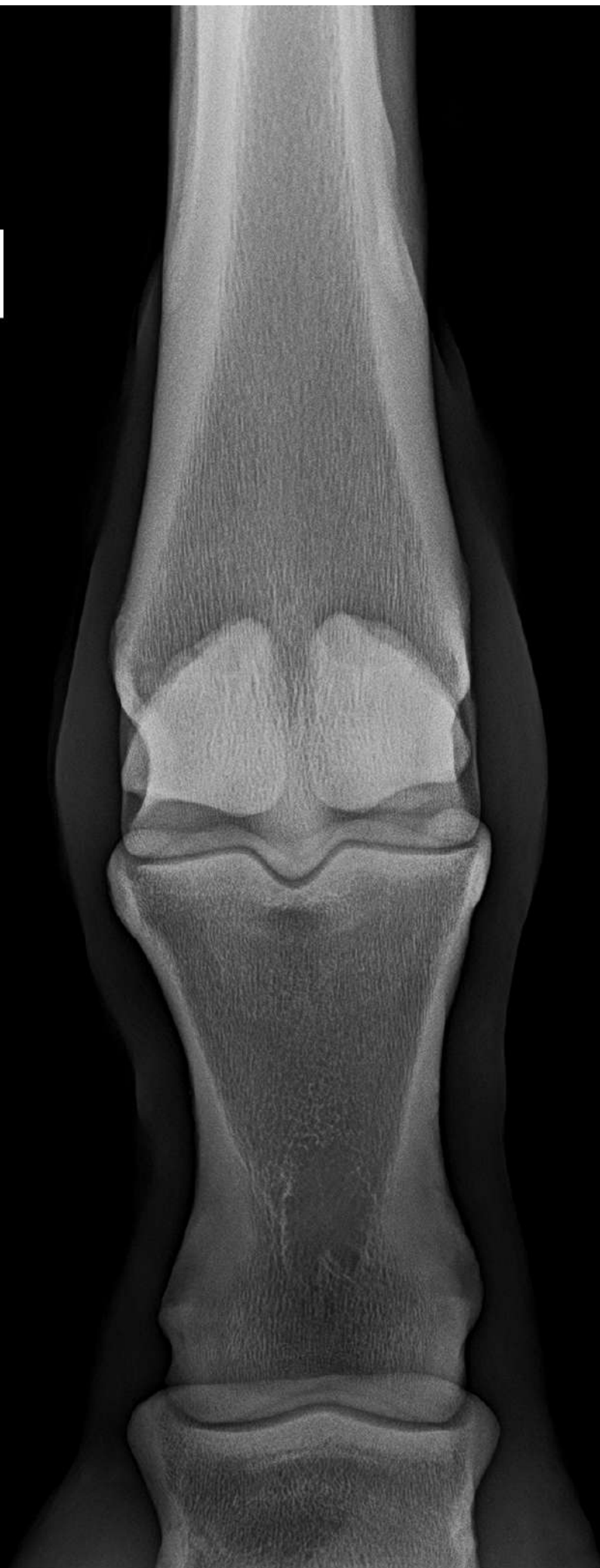

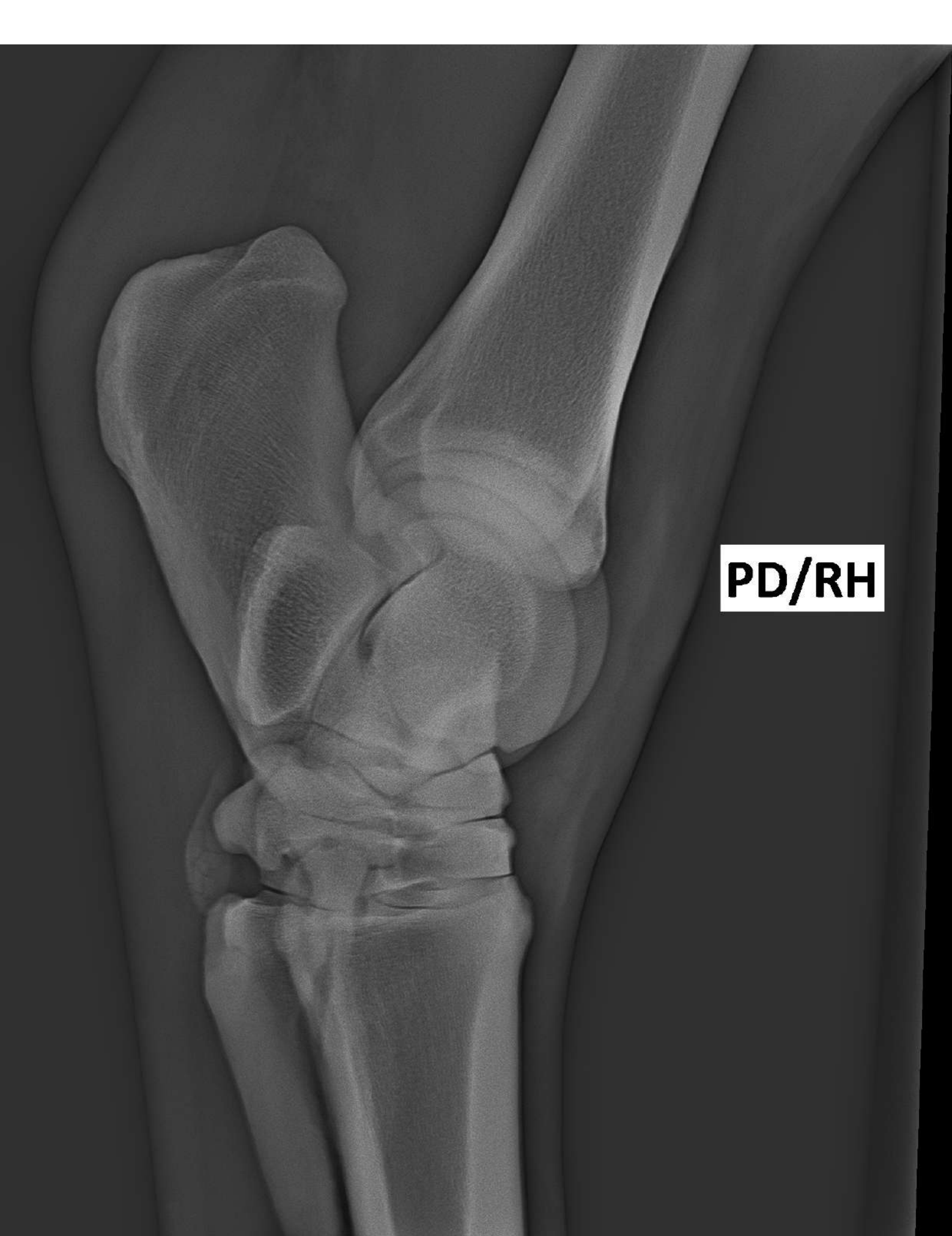

PD/RH

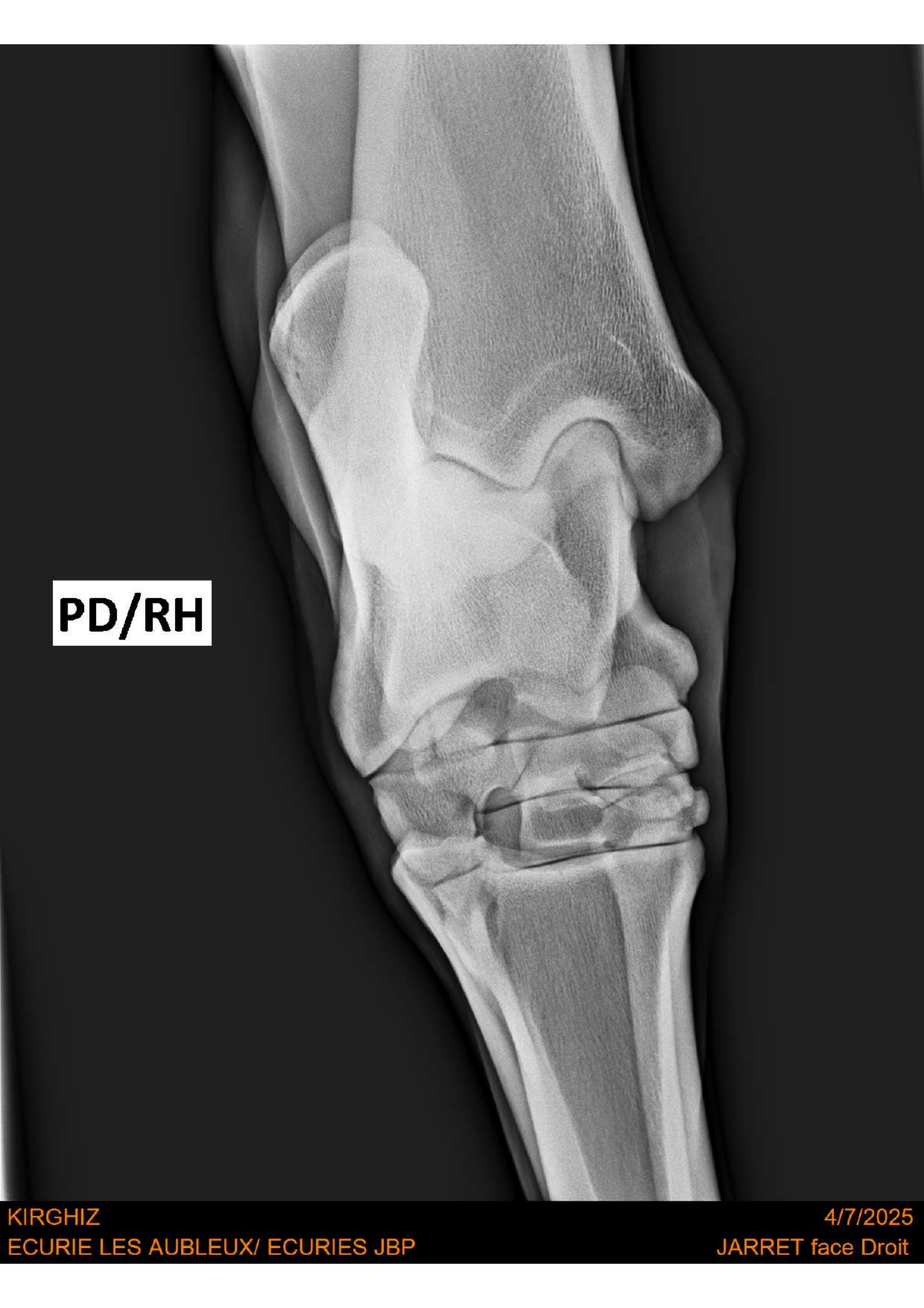

A lateral radiograph of a horse's hock joint. The image shows the distal femur at the top, the tibia below it, and the calcaneus at the bottom. The joint space is visible between the bones. A white rectangular box with the text 'PD/RH' is positioned on the left side of the image.

PD/RH



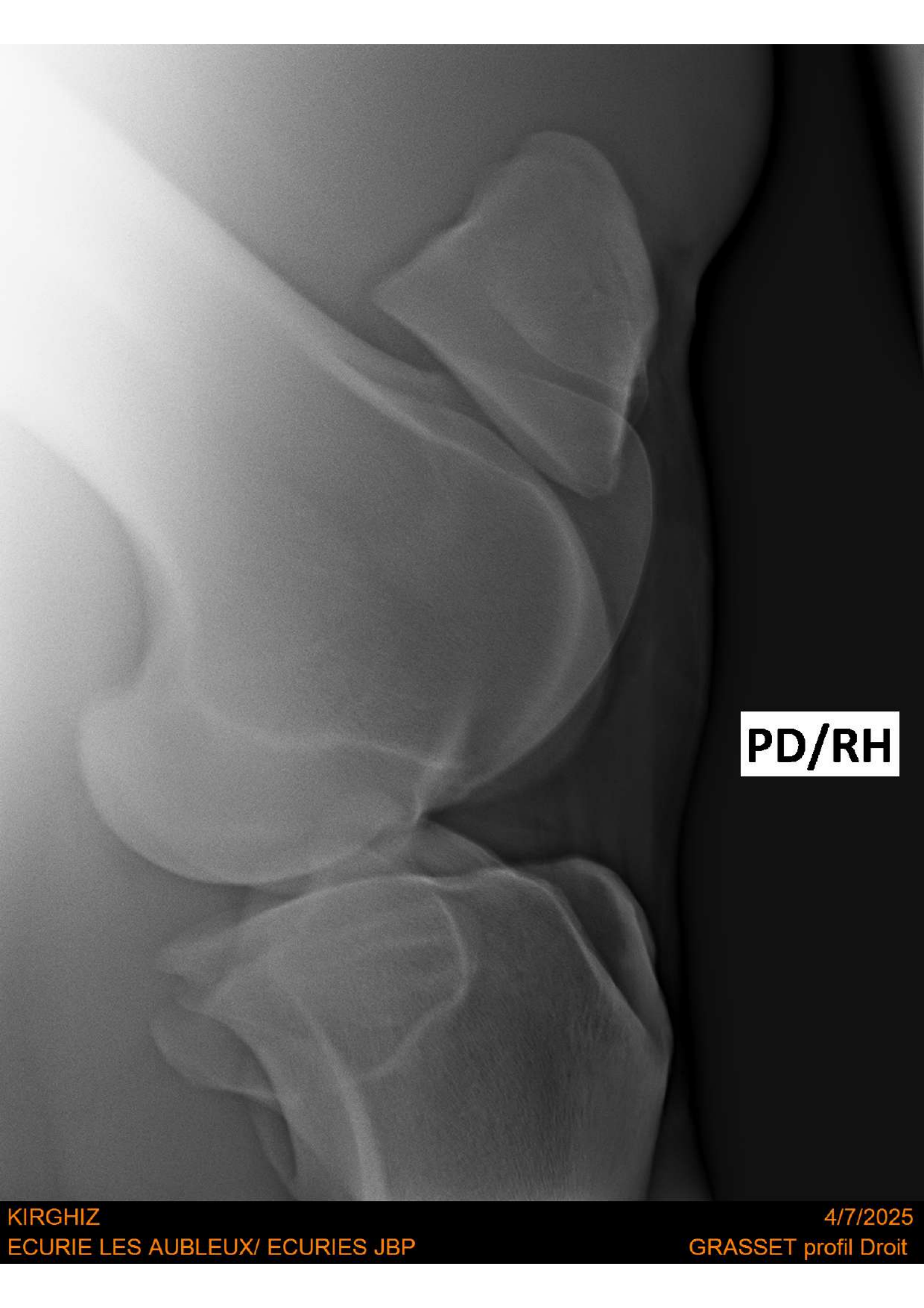

PD/RH



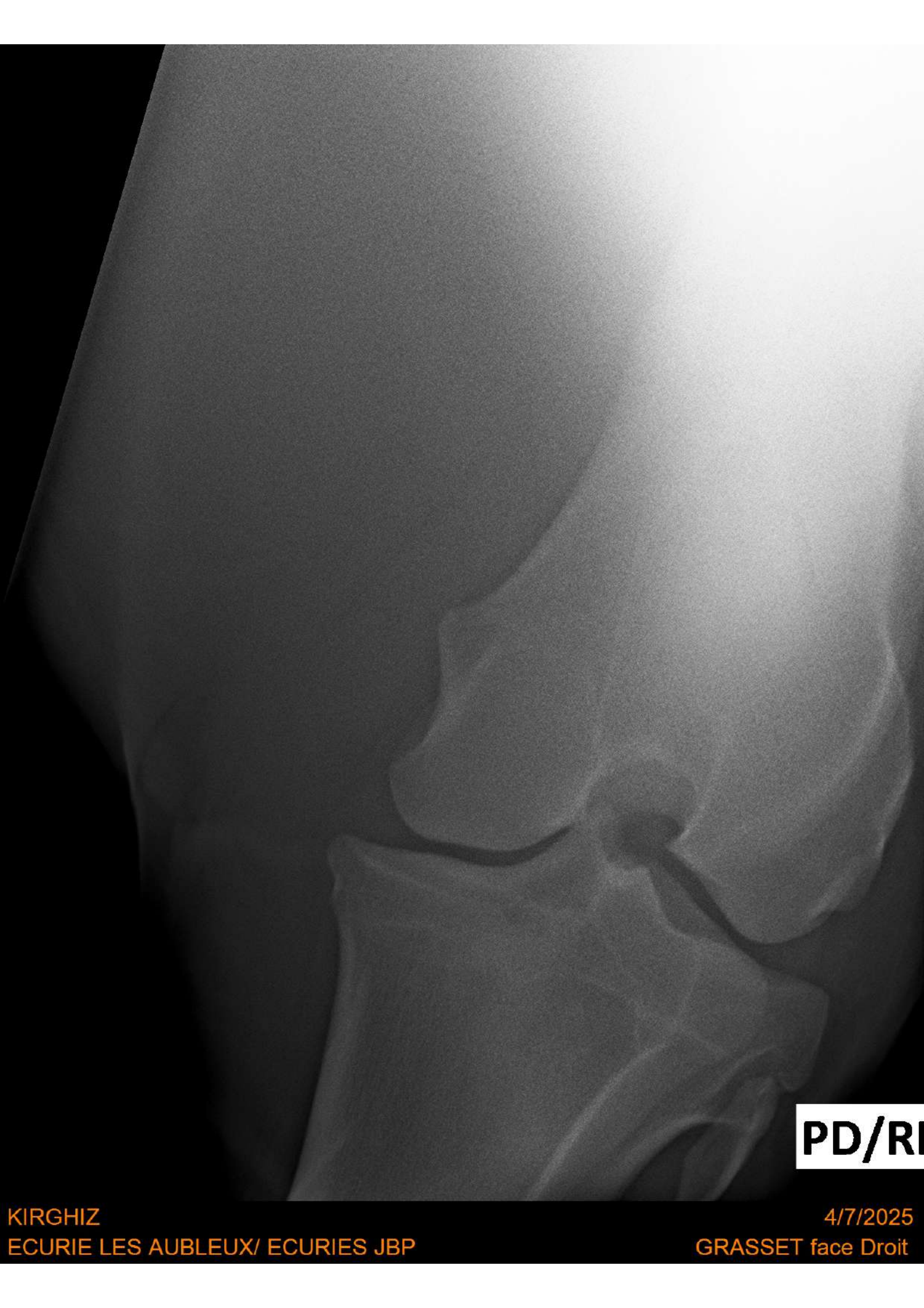

PD/R

KIRGHIZ
ECURIE LES AUBLEUX/ ECURIES JBP

4/7/2025
GRASSET face Droit